NARRA SRINIVAS 19/09/2020 19:41:53

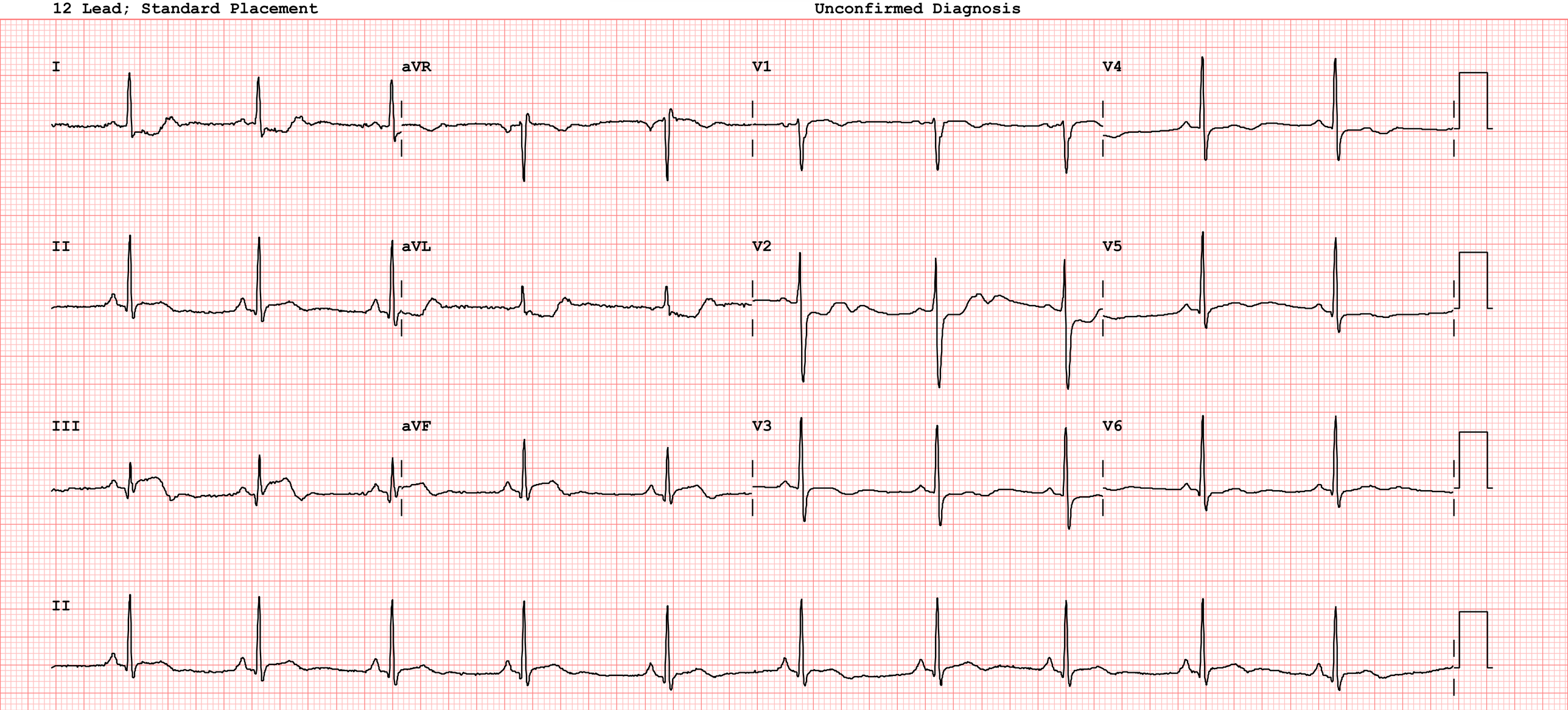
45 Years Male SRINIVASA HEART CENTRE,HNK,WGL.

Rate	63	. SINUS RHYTHM.....normal P axis, V-rate 50- 99
RR	952	. CONSIDER RIGHT ATRIAL ENLARGEMENT.....P >0.24mV limb lead
PR	146	. INFERIOR INFARCT, ACUTE (RCA).....ST>0.10mV in III > II
QRSD	101	. PROBABLE RV INVOLVEMENT, SUGGEST RECORDING RIGHT PRECORDIAL LEADS
QT	398	
QTcB	408	
QTcF	405	
--AXIS--		
P	72	
QRS	43	
T	109	

- ABNORMAL ECG -

>>> Acute MI <<<

12 Lead; Standard Placement Unconfirmed Diagnosis



Device: Speed: 25 mm/sec Limb: 10 mm/mV Chest: 10.0 mm/mV F 60~ 0.15-150 Hz 100B CL P?